Orofacial Myological Disorders ((OMD)
Relationship to Postural Asymr	netry



International Association of Orofacial Myology (IAOM) Convention October 7, 2018 Charlotte, NC

Ron Hruska, MPA, PT



Financial Disclosure:



As founder and executive director, I do have a financial relationship to the Postural Restoration Institute®.

Copyright © 2018 Postural Restoration Institute

Orofacial or oral myofunctional disorders incidence and prevalence is not readily found in present literature review.



Primarily because of the difficulty in placing a number on the incidence of the following:



- abnormal resting posture of orofacial musculature
- · atypical chewing
- abnormal swallowing patterns
- dental malocclusions
- · blocked nasal airways
- · speech problems
- tongue patterns (thrust) associated with forward cranial position (FCP)

Copyright © 2018 Postural Restoration Institute

OMD, in this presentation, will reflect causative associations related to asymmetrical:



- elevated anterior upper ribs (asymmetrical hyperinflation)/posterior positional upper mediastinum, and
- 2. depressed forward cranium (posterior cranial rotation = PCR)

Copyright © 2018 Postural Restoration Institute



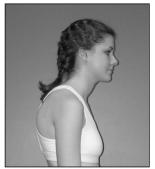

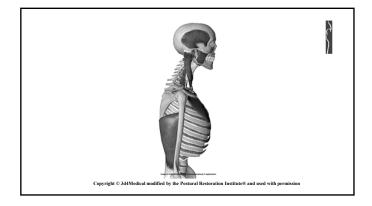

Our altered tongue, hyoid, larynx and vocal cord function can easily be influenced by habitual forward resting of the cranium and upper cervical vertebrae to assist airway management on a respiratory system that depends more on the buccal diaphragm for assisted respiration secondary to the thoracic diaphragm that has lost its zone of apposition (ZOA).

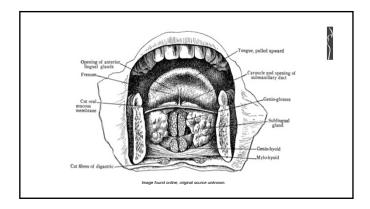

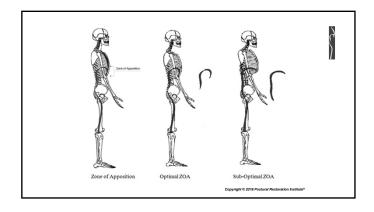

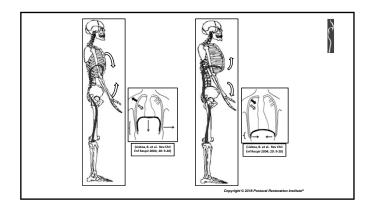

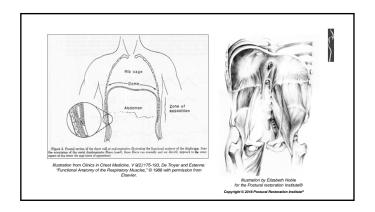

A loss of zone of apposition or a thorax that is twisted and extended, because of hemi-diaphragmatic asymmetrical function, will contribute to a forward cranial position (FCP) and anterior rib elevation (ARE).



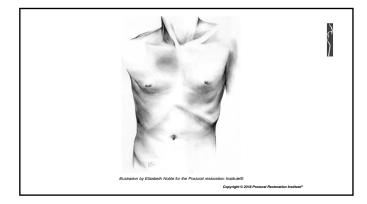

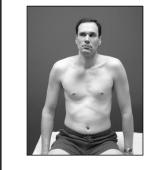

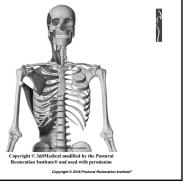

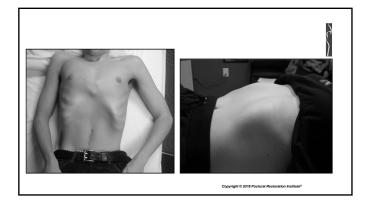

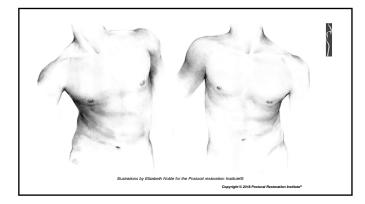

When demand on accessory cervical muscle increases as a result of FCP, ARE and thoracic rotational torsional asymmetry, our tongues thrust forward and sideways against or between the teeth during swallowing, chewing, inhalation or speaking.



Regardless of immature or mature oral behavior, this anterior neck and chest wall contribute to:



- 1. narrow dental arches
- 2. prolonged upper respiratory tract infections
- 3. diastemas (spaces between teeth)
- 4. oral tori
- 5. facial asymmetry
- 6. open bites/malocclusions
- 7. abnormal sucking habits
- 8. orofacial dystonia
- 9. pterygoid weakness
- 10. mandibular elevator hypertonicity

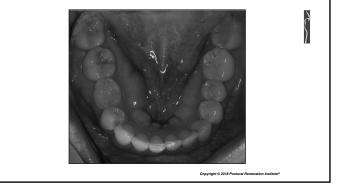

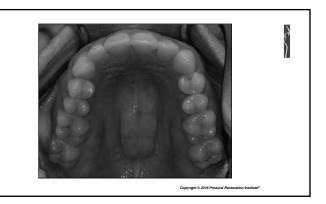

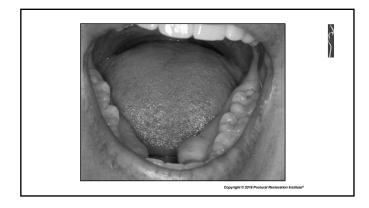

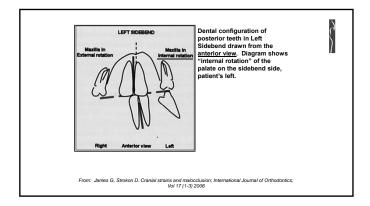



Tongue protrusion assists with stabilization of the accessory respiratory musculature that is neurologically asymmetrically positioned for compensatory inhalation.



Copyright © 2018 Postural Restoration Institute

The tongue may deviate, or push toward the tongues weak side, usually the left side, because mandibles are more often than not oriented to the left.

This is because of asymmetrical lateral neck and chest strength. Right sternocleidomastoids (SCM's) are usually stronger on the right.

Copyright © 2018 Postural Restoration Institut

Non-Compensatory

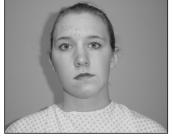

The midline deviation of the tongue observed when it is fully protracted could be more related with language lateralization than handedness, changeable to external pressures. (Han DG, Lee YH 2010)

 $\left. \left. \right\rangle$

Copyright © 2018 Postural Restoration Institut

OMD Conventional Causative Reasoning

Upper airway constriction (deviated nasal septum, enlarged tonsils, rhinitis)

OMD Un-Conventional (PRI) Causative Reasoning

Lower airway constriction (imbalanced hyoid, depressed larynx, elevated anterior rib cage)

Copyright © 2018 Postural Restoration Institute

OMD Conventional Causative Reasoning

General hypotonia

OMD Un-Conventional (PRI) Causative Reasoning

Overactive sympathetic vagal drive, hypervigilance, hyperinflation

OMD Conventio Causative Reason		}
Low-lying resting		
position of the tongue	e position of the anterior thorax	
5		
	Copyright © 2018 Postural Restoration Institute®	
OMD Conventio Causative Reason		
Imbalance in	Imbalance in	Ш
dental growth	vertebral column and rib cage growth	
	in ongo growen	
	Copyright © 2018 Postural Restoration Institute®	
OMD Conventio Causative Reason		8
Inadequate		1
development o		
facial and crani paired bones		

OMD Conventional	
Causative Reasoning	

Inappropriate development of musculature of the head and neck

OMD Un-Conventional (PRI) Causative Reasoning

Inappropriate development of musculature of the thoracic rib cage and spine

Copyright © 2018 Postural Restoration Institute

Regardless of the conventional or unconventional causative thinking, the end result is posture that includes open mouth strategy, where the upper lips are raised (posterior cranial rotation/forward cranial position or PCR/FHP) and the lower jaw is lowered by muscles that elevate the anterior rib cage (anterior rib elevation or ARE).

Copyright © 2018 Postural Restoration Institut

In regular respiration, the tongue (genioglossus) and other muscles of the buccal diaphragm (floor of the mouth) such as the hyoglossus, are electrically involved in coordination with the diaphragm, in a period of time that briefly precedes the contraction of the diaphragm itself.

(Borel, et al. 2012 & Wang, et al. 2007)

		_
During exhalation, the genioglossus moves posteriorly and during inhalation, it moves anteriorly. (Cheng et al. 2008)	}	
Copyright © 2018 Postural Resouration Institute®		
This careful coordination between <u>signals</u> of the peripheral neurons and the <u>orders</u> from the central nervous system can be interrupted by poor symmetry of the thorax and anterior neck with consequential problems in masticatory, deglutition and airway flow.	}	
Copyright © 2018 Postural Restoration Institute®		
		1
The close relationship between the thoracic diaphragm's postural symmetry and the buccal diaphragm's postural consequences can be understood by looking at the attachment sites of the anterior neck and chest muscle.		
Copyright © 2018 Postural Restoration Institute®		

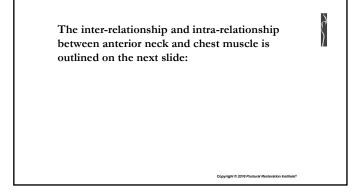

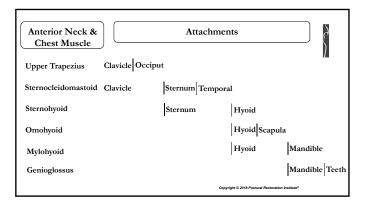

Therefore, an imbalanced, short, or torsionally rotated clavicle on one side, compared to its counterpart, could influence the orientation and position of teeth.

Keep in mind, the greatest influence on PCR/FCP or anterior lateral tongue thrust, are the unilateral scalenes. They move the top cervical vertebrae forward (FHP) and the top ribs up (ARE), or both; contributing to bruxing and clenching from the temporalis muscle, and mandibular stabilization and lowering from the digastrics and suprahyoid muscle.

 $\left.
ight.
ight.$

pyright © 2018 Postural Restoration Institute

The cranium now moves and rotates through its suture's least pattern of resistance, more than it should because the mandible is over-regulated and stabilized in a bed of tonic asymmetrical positioned muscle limiting occipital atlanto, oral airway, pharyngeal, larynx, and glossus alternating and rhythmic function.



ppyright © 2018 Postural Restoration Institute

Supportive Research Findings:



Posterior unilateral cross-bite malocclusions, mouth breathing and narrowing of the upper dental arch are most likely to be related to asymmetric orthopedic anomalies; i.e. oblique shoulder, oblique pelvis, functional leg length differences and scoliosis.

(Monika, et al. 2015 & Korbmacher, et al. 2007)

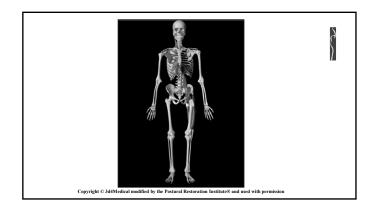

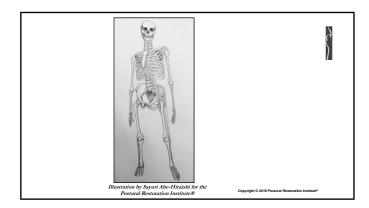

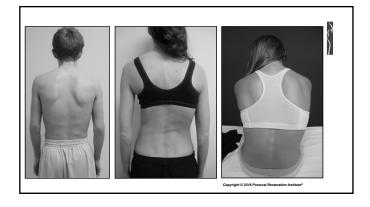

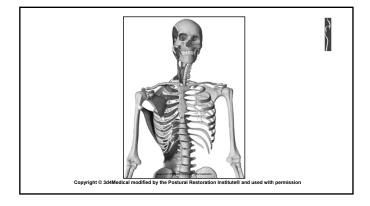



Supportive Research Findings:



Spinal and thoracic deformities predispose a possible difficult airway intubation. Visualization of the glottis becomes difficult due to deviation of epiglottis and larynx in patients with scoliosis or kyphoscoliosis.

(Saracoglu KT, et al. 2015 & Gvozdenovic A, et al. 2012)

Supporti	ve R	lesearc	h Fir	



Hyoid depression usually accompanies a FCP secondary to suprahyoid lengthening and infrahyoid excessive muscle tone and airway size, and stability therefore is compromised in the retrolingual and hypopharyngeal airway region. In order for the tongue and airway to become relaxed, the airway needs to come up (with respect to the base of the neck), and forward (with respect to the head that needs to move back).

(Yamazaki Y, et al. 2017)

Copyright © 2018 Postural Restoration Institute

Obstructive sleep apnea correction can occur and apnea-hypopnea index can be significantly reduced after hyoid suspension surgery. However, alternating movement of the mandible, with simultaneous contralateral movement of the occiput, and ipsilateral movement of the atlas and neck will balance the triplanar tension of the hyoid suspensory and inspiratory (omohyoid and sternohyoid) musculature and fascia, and thus contribute to unobstructed swallowing, voice production (vocal cord function), breathing, and normal postural myological function.

Copyright © 2018 Postural Restoration Institu

Normal postural myological function depends on cyclical jaw movement in food processing. (Palmer JB, et al. 1997)



During chewing (mastication), the tongue pushes laterally and the cheek pushes medially, therefore repositions food on the occlusal surfaces, AND THE OCCLUSAL SURFACES ON THE FOOD before each closing stroke of the teeth.

(Mioche L, et al. 2002)

Copyright © 2018 Postural Restoration Institute®

The tongue moves anteroposteriorly, mediolaterally, and rotates on three axes during chewing. Bilateral chewing is necessary for normal orofacial and postural myology re-patterning and re-positioning. (Mioche L, et al. 2002)

Copyright © 2018 Postural Restoration Institute

Postural Myological Dysfunction (PMD) and Hyoid Considerations

Our oral-pharyngeal and thoracic inlets and outlets depend on this position and alignment.



Copyright © 2018 Postural Restoration Institute®

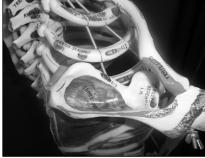

Copyright © 2018 Postural Restoration Institute

Our cervical lordosis and cervical retention of appropriate re-tension, suprahyoid and infrahyoid polyarticular chain of muscle, visual focal flexibility, chest wall and lung wall recoil, and mandibular condylar growth, all depend on this inlet and outlet alignment effort and limitation as well as the management of the mandibular, hyoid and clavicle/first rib "slings" of muscle, which are one in the same.

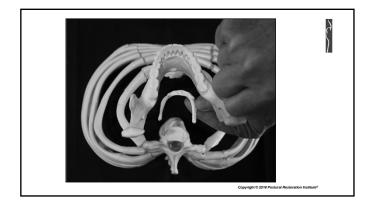

Malalignment management is challenged by normal asymmetrical growth and development, and patterned airflow.



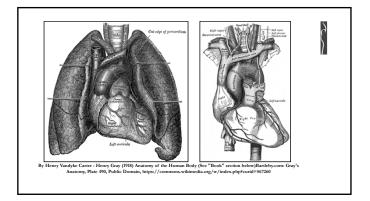

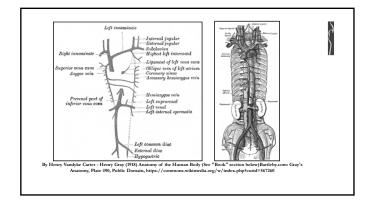

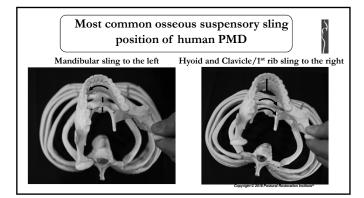

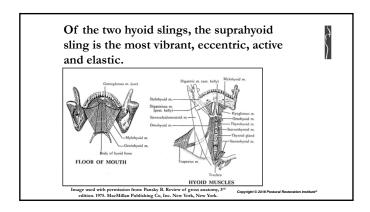

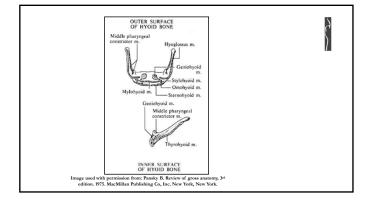

The four muscles of the suprahyoid sling are the digastric, stylohyoid, geniohyoid, and mylohyoid. They are considered pharyngeal muscles with the exception of the geniohyoid muscle.

Copyright © 2018 Postural Restoration Institute®

They all:

- > assist in elevating the hyoid
- widen the esophagus during swallowing

However, for them to effectively work, they require counter or antagonistic balance from the infrahyoid muscle.

	_
The infrahyoid sling muscle positions the hyoid bone from the thorax. They play an active role in swallowing and larynx movement, as well as with depression of the hyoid.	
Capyright © 2018 Postural Restoration Institute [®]	
Maintaining symmetry of the hyoid and balance of the anterior neck, reduces tension of the suprahyoid muscle and dropping (down and back) of the hyoid. (Gonzalez HE, Manus A. 1996)	
Copyright © 2018 Postural Restoration Institute*	
An insecure and imbalanced hyoid poorly elevates the larynx during swallowing, and	
elevates the larynx during swallowing, and epiglottis and pharynx regulation activity behind it.	
ocimia it.	
Copyright © 2018 Postural Resovation Institute*	

Our hyoid, infrahyoid and suprahyoid position depends on depends on our mandibular and thoracic independent unrestricted movement. Asymmetrical restriction of the mandible or upper chest results in hyoid backward, downward and lateral displacement with respect to the forward depressed head and anterior elevated chest.

Copyright © 2018 Postural Restoration Institute

Key Concepts Relating to Infrahyoid and Clavicular Function

Copyright © 2018 Postural Restoration Institute

 We will feel more relaxed, calm and reserved, if we keep the distance between the <u>right</u> posterior manubrium sterni and <u>right</u> anterior superior surface of the scapulae unrestricted and opposed to each other. (PRI Balloon Techniques)

 We need to strive to keep our awareness of apical asymmetrical 'balanced' sense of chest expansion, especially on the <u>right</u> side.

Commission Cold Design I Desig

3. Reciprocal clavicular movement (depression/elevation, anterior rotation/posterior rotation, and protraction/retraction) is required for reduced forward head posture, hyoid depression and retraction, and sternocleidomastoid activity. (Alternating/reciprocal arm swing during gait)

Copyright © 2018 Postural Restoration Institute®

4. We need to keep our clavicles moving forward as our middle chest wall/spine/posterior mediastinum moves back. (Arm reach)



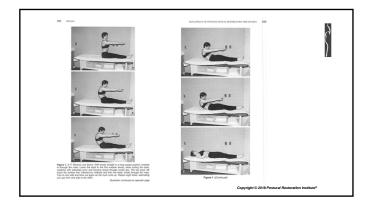























OMD are patterns involving oral or PMD orofacial musculature that first, is influenced by normal human designed postural asymmetry, and second, influences human developmental behavior around this design.

Copyright © 2018 Postural Restoration Institute

This behavior may interfere with balanced orofacial function, normal orofacial growth, or normal structural function.

This is why having a thorough understanding of the asymmetrical patterned relationship between muscles of the mandible, hyoid and sternum is so important in assessing OMD and PMD, and designing an integrative treatment approach.



REFERENCES:

- Borel JC, et al. Influence of CO2 on upper airway muscles and chest wall/diaphragm corticomotor responses assessed by transcranial magnetic stimulation in awake healthy subjects. J Appl Physiol
- Cheng et al. Movement of the tongue during normal breathing in
- awake healthy humans. J Physiol 2008;586(Pt 17):4283-4294.

 Gonzalez HE, Manus A. Forward head posture: Its structure and functional influence on the stomatognathic system, a conceptual study. Journal of Craniomandibular Practice. 1996, 14:71-80.
- Gvozdenovic A, et al. Difficult airway management in a polytraumatized patient with osteogenesis imperfecta and multiple congenital spinal and thoracic deformities and severe kyphoscoliosis: case report. Acta Clin Croat 2012 Sep;51(3):489-491.
- Han DG, Lee YH. Asymmetry of protracted tongue: can it replace the wada test? Med Hypotheses May 2010;74(5):782-783.

- Korbmacher et al. Associations between orthopaedic disturbances and unilateral crossbite in children with asymmetry of the upper cervical spine. Eur J Orthod 2007;29:100-104.
- · Mioche L, et al. A postero-anterior videoflurographic study of the intra-oral management of food in man, Arch Oral Biol 2002 Apr;47(4):267-280.
- Monika et al. Relationships between malocclusion, body posture, and nasopharyngeal pathology in pre-orthodontic children. Med Sci Monit 2015;21:1765-1773.
- Saracoglu KT, et al. Kyphoscoliosis and difficult airway
- management. FNG & Bilim Tip Dergisi 2015;1(1):43-47.

 Wang W, et al. Interaction between genioglossus and diaphragm responses to transcranial magnetic stimulation in awake humans. Exp Physiol 2007;92:739-747.
- · Yamazaki Y, et al. Excessive anterior cervical muscle tone affects hyoid bone kinetics during swallowing in healthy individuals. Clin Interv Aging 2017;12:1903-1910.



_				
		•	•	

Thank You!	
Ron Hruska, MPA, PT Hruska.Ron@posturalrestoration.com	
Postural Restoration Institute	